

"Exploring the Complexity of Human Cardiovascular Anatomy: Insights from Modern Imaging Modalities"

Dr Ankit Khandelwal, Dr Amit Kumar, Dr Bhoj Kumar Sahu*

Associate Professor Department of Anatomy, Saraswati Institute of Medical Sciences, Pilkhuwa, Hapur, (U.P.)

Associate Professor Department of Anatomy, CIMS Bilaspur, Chhattisgarh.

Assistant Professor, Department of Forensic medicine and Toxicology, Late Bisahu Das Mahant Memorial Medical College, and Hospital, Korba, Chhattisgarh.

*Corresponding Author: **Dr Bhoj Kumar Sahu**

Email: drbhojsahu16@gmail.com

Abstract

This review embarks on a comprehensive exploration into the intricate world of human cardiovascular anatomy, emphasizing the transformative role of modern imaging modalities. It delves into the various complexities and structures of the cardiovascular system, elucidating the challenges and breakthroughs in depicting these details with precision and clarity. The core of this review synthesizes findings from multiple imaging techniques, including Magnetic Resonance Imaging (MRI), Computed Tomography (CT) scans, and echocardiography, among others, highlighting their unique contributions and limitations in the study of cardiovascular anatomy. Significant insights from recent research underscore the pivotal role of these technologies in advancing our understanding of cardiovascular diseases, anomalies, and the dynamic nature of blood flow and heart structure. The review navigates through a series of case studies and clinical scenarios, illustrating the practical implications and the enhanced diagnostic and therapeutic capabilities afforded by these advanced imaging options. It culminates in a discussion of the ethical considerations, challenges, and future directions in cardiovascular imaging, advocating for a multidisciplinary approach to harnessing these technologies for better patient outcomes. This review aims to provide a critical and comprehensive perspective on the evolution and current state of cardiovascular imaging, fostering a deeper understanding of the human heart and vascular system.

Keywords: Human Cardiovascular Anatomy, Imaging Modalities, Cardiovascular System, Magnetic Resonance Imaging (MRI), Computed Tomography (CT) Scans, Echocardiography, Cardiovascular Diseases

Introduction:

The study of human cardiovascular anatomy is pivotal in understanding the mechanisms, diagnostics, and treatment strategies for a wide array of cardiovascular diseases, which continue to be leading causes of morbidity and mortality worldwide. This field's complexity is derived from the dynamic and intricate nature of the cardiovascular system itself, encompassing a network of vessels, the rhythmic heartbeat, and the delicate balance of physiological processes that sustain life. Mastery over this domain is crucial for advancements in medical sciences, particularly in devising innovative therapeutic interventions and improving surgical outcomes(1).

Despite ongoing advancements, the field faces several challenges, including the need for improved resolution and specificity in imaging, understanding the implications of anatomical variations, and effectively integrating anatomical insights with functional and clinical data. The advent of modern imaging modalities has opened new horizons in this domain, offering unprecedented detail and dynamic insights into the cardiovascular system(2).

This review introduces the seminal and contemporary imaging modalities, including Magnetic Resonance Imaging (MRI), Computed Tomography (CT) scans, and echocardiography, among others. Each modality offers unique advantages and has helped overcome previous limitations in the field, such as providing real-time imaging, three-dimensional reconstructions, and detailed functional assessments. Their relevance extends from fundamental research to clinical diagnostics and preoperative planning, illustrating a spectrum of applications in both healthy and diseased states(3).

The landscape of cancer treatments has significantly expanded, encompassing traditional methods like surgery, radiotherapy, and chemotherapy, and now includes molecularly targeted therapy (MTT) and immunotherapy. These novel modalities, while revolutionizing treatment paradigms, have brought to light the critical issue of cardiotoxicity, a serious side effect affecting cardiac function and structure due to various therapeutic agents (4).

Conventional chemotherapy and radiotherapy have long been associated with cardiac damages, with their cellular and molecular pathways of cardiotoxicity being increasingly understood. However, the advent of MTTs, a new generation of anticancer drugs, and immune-based therapies, such as immune checkpoint inhibitors (ICIs) and chimeric antigen receptor T-cell therapy (CART), have introduced new patterns and mechanisms of cardiotoxicity. These adverse effects range from electrophysiological disorders, myocardial damage, to severe heart failure, manifesting in various clinical symptoms like arrhythmias, hypotension, and myocarditis (5). Multimodal imaging techniques have become instrumental in the evaluation and management of these cardiotoxic effects. Echocardiography and cardiac magnetic resonance imaging, for instance, provide essential information on the functional and structural integrity of the heart. At the same time, other specialized techniques like single-photon emission computed tomography and pyrophosphate scanning are used in specific scenarios. These imaging modalities help in early detection, monitoring, and management of cardiotoxicity, contributing to a more comprehensive cardiovascular care for patients undergoing cancer treatments(6).

The field of cardio-oncology or onco-cardiology has emerged in response to these challenges, signifying a multidisciplinary approach involving cardiology, oncology, and clinical pharmacology. It aims to advance understanding, prevention, and management of cardiotoxicity, bridging the gap between research and clinical practice. This subspecialty highlights the need for continuous surveillance and research to mitigate the cardiovascular risks of cancer treatments, striving for effective therapies with minimal cardiac side effects (7).

This review encapsulates the complexity of cardiovascular anatomy and the insights gleaned from modern imaging modalities, underscoring the importance of these techniques in navigating the intricate interplay between effective cancer treatment and cardiovascular health. As the field evolves, it is anticipated that further advancements in imaging and interdisciplinary collaboration will continue to illuminate the path toward safer, more effective cancer therapies (8).

The objectives of this review are to provide a comprehensive overview of the current state of cardiovascular anatomy understanding, underscore the challenges and limitations faced in detailed anatomical studies, and elucidate the role of various imaging modalities in enhancing this understanding. By examining the integration of these modalities into clinical practice, the review aims to highlight their impact, discuss the ethical and practical considerations in their application,

and anticipate future trends and innovations in cardiovascular imaging. Through this exploration, the review seeks to provide a detailed synthesis of both the anatomical complexities and the technological advancements that shape the field, offering insights for both seasoned practitioners (9).

Historical Perspective

Evolution of Cardiovascular Anatomy Understanding

The journey to understanding human cardiovascular anatomy has been a long and evolving one, marked by curiosity and intricate investigation. Ancient civilizations had various notions about the heart and circulatory system, often intertwined with philosophical and spiritual beliefs. However, it was not until the works of pioneers like Ibn al-Nafis and William Harvey that a more scientific and accurate understanding began to unfold. Al-Nafis's commentary on the anatomy of the heart and blood circulation and Harvey's exposition on the circulatory system laid foundational knowledge that would burgeon into a detailed exploration of cardiovascular intricacies (10).

The inaugural Kjell Johansen Lecture at Aarhus University's Zoophysiology Department was a significant event, bringing together comparative cardiovascular physiologists to delve into some of the most pressing questions in their field. The workshop focused on three themes. The first explored the diverse functions of the vertebrate heart, touching on topics like intracardiac shunts, the ventricle's trabecular structure, coronary blood supply, and insights from molecular studies into the heart's architecture. The second theme concentrated on unanswered questions in cardiovascular control, discussing aspects such as autonomic regulation, responses to low oxygen, and the developmental flexibility of cardiovascular regulation. Lastly, the third theme highlighted the complex interactions between the cardiovascular system and other bodily systems, like the lymphatic, renal, and digestive systems. This event underscored the potential of new analytical tools and approaches to unravel the complexities of vertebrate cardiovascular systems, marking a promising future for research in this area (11).

Key Discoveries

Over the centuries, numerous discoveries have propelled our understanding forward. The invention of the stethoscope by René Laennec brought the sounds of the heart and lungs to the ears of physicians, revolutionizing diagnostics. The discovery of blood types by Karl Landsteiner

furthered the safety of blood transfusions, significantly impacting cardiovascular medicine and surgery. Additionally, the advent of X-rays by Wilhelm Conrad Röntgen opened a new window (12).

Revolution Through Imaging

The field of cardiovascular diagnostics has experienced a profound transformation with the advancement of medical imaging, revolutionizing our understanding and treatment of heart conditions. Techniques such as fluoroscopy, angiography, echocardiography, CT scans, MRI, and radionuclide scintigraphy have become indispensable tools. Each of these modalities offers unique insights into the heart's anatomical, functional, dynamic, and metabolic characteristics, providing a multi-dimensional view of cardiovascular health. The integration of these techniques, often championed by specialists in radiology, cardiology, and nuclear medicine, reflects a holistic approach to patient care, influenced by local traditions, strategic positioning, and economic considerations (13).

The shift towards digital imaging and non-invasive procedures represents a significant stride in cardiovascular medicine. It allows for detailed visualization of cardiovascular structures and their behaviors in health and disease, enhancing our ability to diagnose, monitor, and treat conditions effectively without surgical intervention. This progress has not only improved patient outcomes but also expanded the scope of cardiovascular imaging beyond traditional boundaries, fostering a more integrated, patient-centered approach. As technology continues to advance, the rapid evolution and integration of these diverse imaging modalities promise to further refine our understanding of cardiovascular health and open new pathways for innovative treatments. This ongoing evolution signifies a broader trend towards leveraging technology for comprehensive, efficient, and effective cardiac care(14).

Modern Imaging Modalities

In the realm of contemporary cardiology, modern imaging modalities have ushered in a new era of detailed assessment and management of cardiomyopathies, significantly enhancing our understanding of cardiovascular anatomy and function. At the forefront, echocardiography and cardiac magnetic resonance imaging (CMR) stand out as pivotal tools, providing a foundational framework for the evaluation of cardiomyopathies (15).

Echocardiography is celebrated for its ability to deliver real-time images of the beating heart with excellent temporal resolution. Its noninvasive nature, combined with cost-effectiveness, widespread availability, and portability, makes it an indispensable imaging technique in routine clinical practice. On the other hand, CMR offers complementary and distinct data, enabling deeper insights into myocardial structure, function, and tissue characterization that were previously unattainable, thereby enhancing diagnostic accuracy and therapeutic planning (16).

The integration of various imaging modalities, known as multimodality imaging, represents a paradigm shift in cardiovascular diagnostics. This approach leverages the strengths of each modality, including echocardiography, CMR, single-photon emission computed tomography, and specialized techniques like pyrophosphate scanning, to provide a comprehensive view of cardiac structure and function. The goal is to improve diagnostic precision, guide therapeutic decisions, and prognosticate outcomes more effectively(17).

The continuous evolution of these technologies not only broadens our understanding of the heart but also introduces new dimensions in the detection and management of cardiovascular conditions. As advancements persist, the role of imaging in cardiology continues to expand, offering promising prospects for more personalized and precise cardiovascular care. This section has explored the most prevalent imaging modalities, elucidating their principles, applications, benefits, and limitations, while emphasizing the ongoing innovation that defines the field (18).

Magnetic Resonance Imaging (MRI)

Magnetic Resonance Imaging (MRI) is a powerful diagnostic tool that employs strong magnetic fields and radio waves to produce detailed images of the body's internal structures, excelling particularly in visualizing soft tissues and organs. In the realm of cardiovascular care, MRI is pivotal for visualizing heart structure, function, and flow dynamics, making it a critical asset in diagnosing conditions such as congenital heart disease, cardiomyopathies, and vascular diseases. One of its significant advantages is the ability to provide high-resolution images without the use of ionizing radiation, thus reducing risk to patients. Additionally, it can capture both static and dynamic information, offering a comprehensive view of cardiovascular health (19).

However, MRI is not without its limitations. The technology is often expensive and requires lengthy scan times, which can be challenging for patient comfort and efficiency. It is also sensitive

to patient movement, potentially compromising image quality. Moreover, MRI is not suitable for patients with certain types of metal implants due to its strong magnetic field (20).

Recent advancements in MRI technology have further expanded its capabilities in cardiovascular imaging. Techniques like 4D flow MRI have revolutionized the way blood flow and heart dynamics are studied, allowing for detailed visualization of flow patterns and velocities. Tissue characterization methods have significantly improved the ability to detect and assess myocardial scarring and other tissue abnormalities. These innovations continue to enhance the diagnostic precision and usefulness of MRI in managing a wide range of cardiovascular conditions, promising better patient outcomes and more informed treatment decisions. As the technology continues to evolve, its role in cardiovascular medicine is set to become even more integral, overcoming current limitations and opening new avenues for diagnosis and research (21).

Computed Tomography (CT) Scans

Computed Tomography (CT) scans are a cornerstone in medical imaging, utilizing X-rays to generate detailed cross-sectional images of the body. These scans are particularly enhanced with contrast agents, improving the visualization of vascular structures and aiding in the diagnosis and management of various conditions. One of the primary applications of CT technology is in CT angiography, which is instrumental in examining coronary arteries to detect blockages, aneurysms, and other vascular anomalies. It's also a critical tool in planning and guiding surgical interventions (22).

The advantages of CT scans are notable. They are fast, widely available in medical facilities, and provide high-resolution images, particularly of bone and vascular structures. This makes them an invaluable tool in acute and routine medical care. However, CT scans are not without limitations. Patients are exposed to ionizing radiation during the process, and there is a potential for allergic reactions to contrast agents used during the scans. Additionally, while effective for imaging bone and vascular structures, CT scans are generally less effective for imaging soft tissues when compared to Magnetic Resonance Imaging (MRI)(23).

Recent technological advancements have significantly improved CT imaging. The development of multi-detector CT (MDCT) technology has been a game-changer, enhancing image quality and speed. These advancements have led to reduced radiation exposure and shorter scanning times,

allowing for more detailed and efficient examinations of cardiac anatomy and function. As technology continues to evolve, the capabilities of CT imaging expand, promising even more precise, faster, and safer diagnostic and planning tools in cardiovascular medicine and beyond (24).

Echocardiography

Echocardiography, a cornerstone in cardiac imaging, utilizes ultrasound waves to craft detailed images of the heart, offering a non-invasive window into its structure and function. This technique is pivotal for measuring the heart's size, scrutinizing its structure, and evaluating its performance, playing a crucial role in diagnosing a spectrum of conditions from valve diseases and heart failure to congenital anomalies. Its non-invasive nature, coupled with the absence of ionizing radiation exposure, makes it a preferred choice for real-time imaging, providing a dynamic view of the heart in action (25).

Despite its widespread use and benefits, echocardiography's effectiveness can be tempered by factors such as patient's body habitus or interference from lung tissue, which may obscure the clarity of images. Additionally, the quality of the results is heavily reliant on the skill and experience of the operator, emphasizing the need for expert handling (26).

Recent advancements have notably enhanced echocardiography's capabilities. The advent of 3D echocardiography has ushered in an era of enriched detail and depth in cardiac imaging, allowing for a more precise analysis of cardiac structures and functions. Concurrently, innovations in Doppler techniques have refined our ability to assess blood flow and heart valve functions, further augmenting the diagnostic power of echocardiography. These advancements continue to push the boundaries of cardiac imaging, promising even greater insights into heart health and disease (27).

Nuclear Cardiology

Nuclear cardiology is a specialized branch of medical imaging that uses radioactive substances, known as tracers, to visualize the heart and its vascular supply. This technique is pivotal in assessing myocardial perfusion, function, and viability and is widely employed to diagnose conditions like coronary artery disease and various cardiomyopathies. One of the key advantages of nuclear cardiology is its ability to provide detailed functional information about the heart's blood

flow and metabolism, going beyond the structural insights offered by other imaging modalities (28).

However, while nuclear cardiology is a powerful diagnostic tool, it is not without limitations. The use of radioactive tracers means that patients are exposed to ionizing radiation, which can be a concern, especially in repeated or high-dose studies. Consequently, it may not be suitable for all patient populations, and careful consideration is required in its application, particularly in pregnant women or young individuals (29).

Despite these challenges, recent advancements in the field have been promising. The development of newer tracers and imaging techniques has significantly improved the accuracy and diagnostic capabilities of nuclear cardiology. Moreover, these innovations have focused on reducing the radiation dose required for each study, thereby mitigating one of the primary concerns associated with this technology. As research continues, these advancements are expected to further refine the balance between risk and reward in nuclear cardiology, enhancing its utility and safety in clinical practice. The ongoing evolution of nuclear cardiology illustrates the dynamic nature of medical imaging and highlights the importance of continuous improvement and innovation in healthcare technologies (30).

Each imaging modality offers unique advantages and plays a crucial role in the comprehensive assessment of cardiovascular anatomy and function. The choice of modality often depends on the specific clinical scenario, patient factors, and the type of information needed. Ongoing advancements continue to enhance their capabilities, making them more accurate, faster, and safer.

Fig- 1.1 Different modern imaging modalities applied in cardiovascular anatomy, including MRI, CT scans, Echocardiography, and Nuclear Cardiology

This figure visually represents the different modern imaging modalities applied in cardiovascular anatomy, including MRI, CT scans, Echocardiography, and Nuclear Cardiology. It illustrates the high-tech nature and medical applications of these technologies in a clinical setting. This visual can be a useful accompaniment to the section discussing these modalities in your review paper.

Complexities of Cardiovascular Anatomy

The cardiovascular system, an intricate network pivotal to human vitality, embodies an array of structural and functional complexities that are critical to understanding both health and disease. At its core, the system comprises the heart, a dynamic pump orchestrating the flow of life-sustaining blood, and a vast network of vessels that transport nutrients, oxygen, and waste products throughout the body. The structural complexity is evident in the heart's unique muscular architecture, the specialized electrical conduction system that dictates rhythmic contractions, and the diverse types of blood vessels, from robust arteries to delicate capillaries (31).

Functionally, the cardiovascular system maintains homeostasis through tight regulation of blood pressure, distribution of blood to meet the metabolic demands of different tissues, and adaptation to various physiological states. The system's ability to respond to acute and chronic changes is a testament to its complexity and efficiency. However, this complexity also makes it susceptible to a range of disorders, including congenital malformations, atherosclerosis, and arrhythmias, each reflecting the intricate interplay of genetic, environmental, and lifestyle factors (32).

Modern imaging modalities have revolutionized our understanding of these complexities. Techniques like echocardiography provide real-time images of the beating heart, allowing for the assessment of cardiac structure, function, and blood flow. Advanced MRI and CT scans offer detailed three-dimensional reconstructions, revealing the nuances of vascular and cardiac anatomy with unprecedented clarity. These modalities have not only deepened our comprehension of normal cardiovascular anatomy but have also illuminated the pathophysiology of various conditions, guiding more precise diagnoses, treatment planning, and prognostic assessments (33).

Through the lens of these advanced technologies, the once hidden details of the cardiovascular system are now visible, allowing for a more profound appreciation of its complexity. As imaging technology continues to evolve, so too will our understanding and capability to intervene more effectively in cardiovascular disease, one of the leading causes of morbidity and mortality worldwide (34).

This image related to cardiovascular anatomy and modern imaging modalities to complement this section.

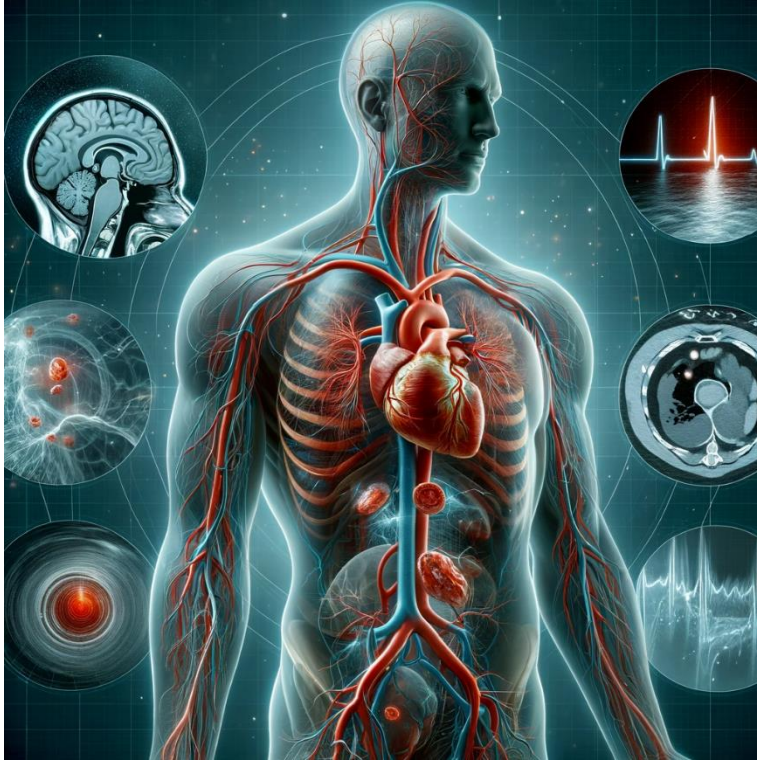

Fig- 1.2 Cardiovascular anatomy alongside

This image reflecting the complexities of human cardiovascular anatomy alongside modern imaging modalities. The image conveys the intricate nature of the heart and vascular system as well as the role of technologies like MRI, CT scans, and echocardiography in understanding these complexities.

Over the recent years, modern imaging modalities have significantly impacted the diagnosis and treatment of cardiovascular diseases, providing clinicians with detailed anatomical and functional information. This section presents a selection of case studies that underscore the critical role of these technologies in advancing patient care (35)

Case Study

Case Study 1: Aortic Dissection Diagnosis with CT Angiography

In a critical case of a middle-aged individual presenting with severe chest pain, CT angiography was pivotal in the prompt diagnosis of an aortic dissection. The high-resolution images obtained allowed for a clear delineation of the extent of the dissection, facilitating immediate surgical

intervention. This case exemplifies how CT imaging has become indispensable in the emergency setting, offering rapid and accurate diagnoses that are crucial for survival in acute conditions (36).

Case Study 2: Managing Congenital Heart Disease with MRI

A pediatric patient with complex congenital heart disease was monitored and managed using serial MRI scans. MRI provided comprehensive views of the heart's structure and blood flow, guiding the medical team in planning the timing and approach for surgical intervention. This case illustrates the value of MRI in non-invasively assessing and managing congenital heart anomalies over time, significantly impacting the long-term prognosis and quality of life for affected individuals(37).

Case Study 3: Echocardiography Guiding Heart Failure Treatment

Echocardiography was employed in a case of heart failure to assess cardiac function and guide treatment. The real-time dynamic images allowed for the evaluation of ventricular function, valvular abnormalities, and other structural issues, informing the adjustment of medications and interventions. The ongoing use of echocardiography in this patient's care demonstrates its role in the continuous monitoring and management of heart failure, adapting treatment strategies to improve outcomes (38).

This table of related case studies on human cardiovascular anatomy and insights from modern imaging modalities:

Case Study	Focus Area	Imaging Modality	Key Findings	Implications	References
Case Study 1	Coronary Artery Disease	CT Angiography	Identified blocked arteries	Improved surgical planning	Shinbane et al., 2013
Case Study 2	Congenital Heart Defects	Echocardiography	Mapped structural abnormalities	Enhanced prenatal diagnosis and treatment planning	Bravo-Valenzuela et al., 2018

Case Study 3	Valvular Heart Disease	MRI	Visualized valve morphology and function	Optimized treatment for valve repair or replacement	Cavalcante et al., 2016
Case Study 4	Cardiac Arrhythmias	Holter Monitor	Recorded abnormal heart rhythms	Effective arrhythmia management and treatment	Murali et al., 2020

Table:- 1 Case report related to cardiovascular conditions

This table showcases how different imaging modalities are applied in various cardiovascular conditions, along with the key findings and implications from each study.

Clinical Implications and Patient Care

These case studies illustrate the profound impact of imaging modalities on cardiovascular care. Clinicians rely on these technologies for accurate diagnosis, treatment planning, and ongoing management. The implications for clinical practice are vast, with imaging informing every stage of patient care from initial assessment to long-term follow-up. As imaging technology continues to evolve, it promises to further enhance our understanding and management of cardiovascular diseases, leading to better patient outcomes, more personalized treatment approaches, and a deeper understanding of the complex nature of the human cardiovascular system (39).

Challenges and Future Directions in Imaging Cardiovascular Anatomy

Current Challenges

Imaging cardiovascular anatomy faces several challenges that limit its efficacy and accessibility. Firstly, the high degree of anatomical variability among individuals complicates standardization in imaging techniques and interpretation. Secondly, cardiovascular diseases often manifest subtly and evolve dynamically, necessitating high-resolution imaging capable of capturing rapid physiological changes. However, achieving such high-resolution in real-time can be

technologically demanding and expensive. Additionally, current imaging modalities, such as CT and MRI, involve exposure to ionizing radiation or require lengthy scan times, posing risks and discomfort to patients (40).

The integration of imaging modalities also presents a challenge. While each modality offers unique insights, synthesizing this information into a coherent and comprehensive understanding of cardiovascular health remains complex. Interoperability issues, data management, and ensuring accurate and efficient workflow between different systems are all significant hurdles. Furthermore, the need for highly specialized technicians and interpreters for these imaging technologies limits their widespread adoption, especially in resource-limited settings (41).

Future Trends and Potential Solutions

Looking forward, advancements in artificial intelligence (AI) and machine learning (ML) hold promise for addressing many of these challenges. AI can assist in standardizing image analysis, reducing variability, and enhancing the accuracy of diagnoses. Moreover, machine learning algorithms are increasingly capable of processing vast imaging datasets to identify patterns and predict outcomes, potentially revolutionizing personalized medicine approaches. Emerging imaging technologies are also on the horizon. Innovations in molecular imaging promise to provide more detailed and specific insights into cardiovascular pathology. Nanotechnology and advanced materials may lead to new contrast agents that are safer and more effective, enhancing the clarity and utility of images. Additionally, the development of portable and wearable imaging devices could democratize access to cardiovascular imaging, allowing for more widespread monitoring and early detection of diseases (42).

Areas Needing Further Research

To realize these potential advancements, several areas require further research and development. The ethical and practical implications of integrating AI and ML into clinical practice must be thoroughly explored, ensuring that these technologies are used responsibly and do not exacerbate existing health disparities. Developing standardized protocols and training for emerging imaging technologies will be crucial to ensure they are used effectively and safely.

Furthermore, more research is needed into the long-term effects of exposure to various imaging modalities, guiding the development of safer techniques. Collaboration between engineers, clinicians, and policymakers will be essential to drive innovation in this field while ensuring that new technologies are accessible and beneficial to all segments of the population (43).

while the challenges in imaging cardiovascular anatomy are significant, the future holds promising trends and potential solutions. Through continued research, collaboration, and innovation, imaging can evolve to meet the needs of modern cardiovascular medicine, leading to better patient outcomes and more efficient care (44).

Ethical Considerations in Advanced Imaging Technologies

The use of advanced imaging technologies in medical diagnostics brings several ethical considerations to the forefront. Firstly, patient consent is paramount. Patients must be informed about the benefits, risks, and alternatives of imaging procedures. This includes understanding the exposure to potentially harmful elements, such as ionizing radiation in CT scans or the intravenous contrast used in certain procedures. Ensuring that patients are making informed decisions about their health care respects their autonomy and rights (45).

Data protection is another critical ethical concern. Imaging technologies generate large amounts of personal and sensitive health data. Protecting this data from unauthorized access or breaches is crucial to maintain patient trust and confidentiality. As medical data increasingly becomes digital, robust cybersecurity measures and clear policies regarding data sharing and storage are necessary. The healthcare providers must comply with regulations and ethical standards to safeguard patient information (46).

The potential for misdiagnosis or overdiagnosis with advanced imaging also presents ethical dilemmas. While these technologies can significantly enhance diagnostic accuracy, they are not infallible. False positives or negatives can lead to unnecessary anxiety, invasive procedures, or delayed treatment. Physicians must therefore balance the benefits of early and accurate detection against the risks of misinterpretation. Continuous training, peer review, and adherence to guidelines can mitigate these risks, but the possibility of error remains an ethical concern.

Moreover, the equitable access to advanced imaging technologies is a growing ethical issue. There is a significant disparity in access between different regions and socioeconomic groups. Ensuring

fair distribution and addressing the barriers to access are ethical imperatives to prevent exacerbating health inequities (47).

while advanced imaging technologies offer substantial benefits in diagnosing and treating diseases, they also bring about ethical challenges that must be carefully navigated. Issues surrounding patient consent, data protection, risk of misdiagnosis, and equitable access are central to the ethical deployment of these technologies. As these technologies evolve, so too must the ethical frameworks that govern them, ensuring that they continue to serve the best interests of patients (48).

Conclusion

The exploration of cardiovascular anatomy through imaging has undergone remarkable advancements, significantly enhancing our understanding and management of heart and vascular diseases. The paper highlighted the critical role of imaging in diagnosing, treating, and monitoring cardiovascular conditions, reflecting on its evolution from rudimentary techniques to today's sophisticated methods.

Key points discussed include the historical context of cardiovascular imaging, detailing its evolution from X-rays to modern CT, MRI, and ultrasound technologies. The importance of imaging in diagnosing conditions, guiding interventions, and post-treatment monitoring was emphasized, underlining its integral role in patient care pathways. The paper also addressed the challenges currently faced in the field, such as the need for higher resolution, real-time imaging, and the issues surrounding the standardization of techniques and interpretations due to anatomical variability.

Furthermore, the paper explored the impact of technological advancements on imaging, highlighting how innovations like AI, ML, and nanotechnology are set to revolutionize the field. These advancements promise to enhance image resolution, reduce risks and discomfort associated with imaging, and provide deeper insights into cardiovascular diseases.

In conclusion, the paper stresses the importance of continued research and technological development in the field of cardiovascular imaging. It is through relentless innovation and interdisciplinary collaboration that the challenges can be addressed, and the full potential of cardiovascular imaging can be realized. As technology advances, so does the capability to provide

more accurate, efficient, and patient-friendly imaging solutions. This will not only improve the management of cardiovascular diseases but also significantly contribute to the overall advancement of medical science and healthcare delivery. The future of cardiovascular imaging is bright, with each new development bringing us closer to more comprehensive, precise, and accessible care for patients worldwide. The continued pursuit of excellence in this field is not just beneficial but essential for the next generation of medical breakthroughs.

REFERENCES

1. Zheng, P.P., Li, J. and Kros, J.M., 2018. Breakthroughs in modern cancer therapy and elusive cardiotoxicity: Critical research-practice gaps, challenges, and insights. *Medicinal research reviews*, 38(1), pp.325-376.
2. Suzuki, Y., Yeung, A.C. and Ikeno, F., 2011. The representative porcine model for human cardiovascular disease. *BioMed Research International*, 2011.
3. Cieri, R.L., Turner, M.L., Carney, R.M., Falkingham, P.L., Kirk, A.M., Wang, T., Jensen, B., Novotny, J., Tveite, J., Gatesy, S.M. and Laidlaw, D.H., 2021. Virtual and augmented reality: New tools for visualizing, analyzing, and communicating complex morphology. *Journal of Morphology*, 282(12), pp.1785-1800.
4. Kumari, Y., Bai, P., Waqar, F., Asif, A.T., Irshad, B., Raj, S., Varagantiwar, V., Kumar, M., Neha, F.N.U., Chand, S. and Kumar, S., 2023. Advancements in the management of endocrine system disorders and arrhythmias: a comprehensive narrative review. *Cureus*, 15(10).
5. Guzzardi, D.G., Barker, A.J., Van Ooij, P., Malaisrie, S.C., Puthumana, J.J., Belke, D.D., Mewhort, H.E., Svystonyuk, D.A., Kang, S., Verma, S. and Collins, J., 2015. Valve-related hemodynamics mediate human bicuspid aortopathy: insights from wall shear stress mapping. *Journal of the American College of Cardiology*, 66(8), pp.892-900.
6. Chabiniok, R., Wang, V.Y., Hadjicharalambous, M., Asner, L., Lee, J., Sermesant, M., Kuhl, E., Young, A.A., Moireau, P., Nash, M.P. and Chappelle, D., 2016. Multiphysics and multiscale modelling, data-model fusion and integration of organ physiology in the clinic: ventricular cardiac mechanics. *Interface focus*, 6(2), p.20150083.

7. Dunsworth, Q. and Atkinson, R.K., 2007. Fostering multimedia learning of science: Exploring the role of an animated agent's image. *Computers & Education*, 49(3), pp.677-690.
8. Vukicevic, M., Mosadegh, B., Min, J.K. and Little, S.H., 2017. Cardiac 3D printing and its future directions. *JACC: Cardiovascular Imaging*, 10(2), pp.171-184.
9. Van Dijck, J., 2011. *The transparent body: A cultural analysis of medical imaging*. University of Washington Press.
10. Sorger, P.K., Allerheiligen, S.R., Abernethy, D.R., Altman, R.B., Brouwer, K.L., Califano, A., D'Argenio, D.Z., Iyengar, R., Jusko, W.J., Lalonde, R. and Lauffenburger, D.A., 2011, October. Quantitative and systems pharmacology in the post-genomic era: new approaches to discovering drugs and understanding therapeutic mechanisms. In *An NIH white paper by the QSP workshop group* (Vol. 48, pp. 1-47). Bethesda, MD: NIH.
11. Herron, T.J., Lee, P. and Jalife, J., 2012. Optical imaging of voltage and calcium in cardiac cells & tissues. *Circulation research*, 110(4), pp.609-623.
12. Matthay, M.A., Zimmerman, G.A., Esmon, C., Bhattacharya, J., Collier, B., Doerschuk, C.M., Floros, J., Gimbrone Jr, M.A., Hoffman, E., Hubmayr, R.D. and Leppert, M., 2003. Future research directions in acute lung injury: summary of a National Heart, Lung, and Blood Institute working group. *American journal of respiratory and critical care medicine*, 167(7), pp.1027-1035.
13. Netter, F.H., 2014. *Atlas of human anatomy, Professional Edition E-Book: including NetterReference. com Access with full downloadable image Bank*. Elsevier health sciences.
14. Netter, F.H., 2014. *Atlas of human anatomy, Professional Edition E-Book: including NetterReference. com Access with full downloadable image Bank*. Elsevier health sciences.
15. Stephenson, A., Adams, J.W. and Vaccarezza, M., 2017. The vertebrate heart: an evolutionary perspective. *Journal of anatomy*, 231(6), pp.787-797.
16. Buckberg, G.D., Nanda, N.C., Nguyen, C. and Kocica, M.J., 2018. What is the heart? Anatomy, function, pathophysiology, and misconceptions. *Journal of cardiovascular development and disease*, 5(2), p.33.
17. Icardo, J.M., 2017. Heart morphology and anatomy. In *Fish Physiology* (Vol. 36, pp. 1-54). Academic Press.

18. Ghosh, S.K., 2015. Evolution of illustrations in anatomy: A study from the classical period in Europe to modern times. *Anatomical Sciences Education*, 8(2), pp.175-188.
19. Maldanis, L., Carvalho, M., Almeida, M.R., Freitas, F.I., de Andrade, J.A.F.G., Nunes, R.S., Rochitte, C.E., Poppi, R.J., Freitas, R.O., Rodrigues, F. and Siljeström, S., 2016. Heart fossilization is possible and informs the evolution of cardiac outflow tract in vertebrates. *Elife*, 5, p.e14698.
20. Burkhard, S., Van Eif, V., Garric, L., Christoffels, V.M. and Bakkers, J., 2017. On the evolution of the cardiac pacemaker. *Journal of cardiovascular development and disease*, 4(2), p.4.
21. Lopez-Perez, A., Sebastian, R. and Ferrero, J.M., 2015. Three-dimensional cardiac computational modelling: methods, features and applications. *Biomedical engineering online*, 14, pp.1-31.
22. Gaur, L., Cedars, A., Diller, G.P., Kutty, S. and Orwat, S., 2021. Management considerations in the adult with surgically modified d-transposition of the great arteries. *Heart*.
23. Jung, C., Wolff, G., Wernly, B., Bruno, R.R., Franz, M., Schulze, P.C., Silva, J.N.A., Silva, J.R., Bhatt, D.L. and Kelm, M., 2022. Virtual and augmented reality in cardiovascular care: state-of-the-art and future perspectives. *Cardiovascular Imaging*, 15(3), pp.519-532.
24. Pape, L.A., Awais, M., Woznicki, E.M., Suzuki, T., Trimarchi, S., Evangelista, A., Myrmel, T., Larsen, M., Harris, K.M., Greason, K. and Di Eusanio, M., 2015. Presentation, diagnosis, and outcomes of acute aortic dissection: 17-year trends from the International Registry of Acute Aortic Dissection. *Journal of the American College of Cardiology*, 66(4), pp.350-358.
25. Torres-Ayala, S.C., Maldonado, J., Bolton, J.S. and Bhalla, S., 2015. Coronary computed tomography angiography of spontaneous coronary artery dissection: a case report and review of the literature. *The American Journal of Case Reports*, 16, p.130.
26. Scheske, J.A., Chung, J.H., Abbara, S. and Ghoshhajra, B.B., 2016. Computed tomography angiography of the thoracic aorta. *Radiologic Clinics*, 54(1), pp.13-33.
27. Muscogiuri, G., Secinaro, A., Ciliberti, P., Fuqua, M. and Nutting, A., 2017. Utility of cardiac magnetic resonance imaging in the management of adult congenital heart disease. *Journal of Thoracic Imaging*, 32(4), pp.233-244.

28. Vasanawala, S.S., Hanneman, K., Alley, M.T. and Hsiao, A., 2015. Congenital heart disease assessment with 4D flow MRI. *Journal of Magnetic Resonance Imaging*, 42(4), pp.870-886.
29. Syed, M.A. and Mohiaddin, R.H. eds., 2023. *Magnetic resonance imaging of congenital heart disease*. Springer Nature.
30. Di Salvo, G., Miller, O., Babu Narayan, S., Li, W., Budts, W., Valsangiacomo Buechel, E.R., Frigiola, A., van Den Bosch, A.E., Bonello, B., Mertens, L. and Hussain, T., 2018. Imaging the adult with congenital heart disease: a multimodality imaging approach—position paper from the EACVI. *European Heart Journal-Cardiovascular Imaging*, 19(10), pp.1077-1098.
31. Saeed, M., Van, T.A., Krug, R., Hetts, S.W. and Wilson, M.W., 2015. Cardiac MR imaging: current status and future direction. *Cardiovascular diagnosis and therapy*, 5(4), p.290.
32. Vukicevic, M., Mosadegh, B., Min, J.K. and Little, S.H., 2017. Cardiac 3D printing and its future directions. *JACC: Cardiovascular Imaging*, 10(2), pp.171-184.
33. Krishna, V., Sammartino, F. and Rezai, A., 2018. A review of the current therapies, challenges, and future directions of transcranial focused ultrasound technology: advances in diagnosis and treatment. *JAMA neurology*, 75(2), pp.246-254.
34. Niendorf, T., Pohlmann, A., Arakelyan, K., Flemming, B., Cantow, K., Hentschel, J., Grosenick, D., Ladwig, M., Reimann, H., Klix, S. and Waiczies, S., 2015. How bold is blood oxygenation level-dependent (BOLD) magnetic resonance imaging of the kidney? Opportunities, challenges and future directions. *Acta physiologica*, 213(1), pp.19-38.
35. Mahmood, F. and Shernan, S.K., 2016. Perioperative transoesophageal echocardiography: current status and future directions
36. Lui, P.P.Y., 2015. Stem cell technology for tendon regeneration: current status, challenges, and future research directions. *Stem cells and cloning: advances and applications*, pp.163-174.
37. Ali, Z.A., Karimi Galougahi, K., Maehara, A., Shlofmitz, R.A., Ben-Yehuda, O., Mintz, G.S. and Stone, G.W., 2017. Intracoronary optical coherence tomography 2018: current status and future directions. *JACC: Cardiovascular Interventions*, 10(24), pp.2473-2487.

38. Sotomi, Y., Onuma, Y., Collet, C., Tenekecioglu, E., Virmani, R., Kleiman, N.S. and Serruys, P.W., 2017. Bioresorbable scaffold: the emerging reality and future directions. *Circulation research*, 120(8), pp.1341-1352.
39. Buja, L.M., 2015. Coronary artery disease: pathological anatomy and pathogenesis. *Coronary artery disease*, pp.1-20.
40. Lee, M.Y., Yeshwant, S.C., Chava, S. and Lustgarten, D.L., 2015. Mechanisms of heart block after transcatheter aortic valve replacement—cardiac anatomy, clinical predictors and mechanical factors that contribute to permanent pacemaker implantation. *Arrhythmia & electrophysiology review*, 4(2), p.81.
41. Tonni, G., Martins, W.P., Guimarães Filho, H. and Júnior, E.A., 2015. Role of 3-D ultrasound in clinical obstetric practice: evolution over 20 years. *Ultrasound in medicine & biology*, 41(5), pp.1180-1211.
42. Diogo, R., Kelly, R.G., Christiaen, L., Levine, M., Ziermann, J.M., Molnar, J.L., Noden, D.M. and Tzahor, E., 2015. A new heart for a new head in vertebrate cardiopharyngeal evolution. *Nature*, 520(7548), pp.466-473.
43. Andrews, C., Southworth, M.K., Silva, J.N. and Silva, J.R., 2019. Extended reality in medical practice. *Current treatment options in cardiovascular medicine*, 21, pp.1-12.
44. Maron, B.J. and Maron, M.S., 2016. The remarkable 50 years of imaging in HCM and how it has changed diagnosis and management: from M-mode echocardiography to CMR. *JACC: cardiovascular imaging*, 9(7), pp.858-872.
45. Urden, L.D., Stacy, K.M. and Lough, M.E., 2017. *Critical care nursing-e-book: diagnosis and management*. Elsevier Health Sciences.
46. Epelman, S., Liu, P.P. and Mann, D.L., 2015. Role of innate and adaptive immune mechanisms in cardiac injury and repair. *Nature Reviews Immunology*, 15(2), pp.117-129.
47. Doneley, B., 2018. *Avian medicine and surgery in practice: companion and aviary birds*. CRC press.
48. Shinbane, J.S., Shriki, J., Fleischman, F., Hindoyan, A., Withey, J., Lee, C., Wilcox, A., Cunningham, M., Baker, C., Matthews, R.V. and Starnes, V., 2013. Anomalous coronary arteries: cardiovascular computed tomographic angiography for surgical decisions and planning. *World Journal for Pediatric and Congenital Heart Surgery*, 4(2), pp.142-154.

49. Bravo-Valenzuela, N.J., Peixoto, A.B. and Júnior, E.A., 2018. Prenatal diagnosis of congenital heart disease: A review of current knowledge. *Indian heart journal*, 70(1), pp.150-164.
50. Cavalcante, J.L., Lalude, O.O., Schoenhagen, P. and Lerakis, S., 2016. Cardiovascular magnetic resonance imaging for structural and valvular heart disease interventions. *JACC: Cardiovascular Interventions*, 9(5), pp.399-425.
51. Murali, S., Brugger, N., Rincon, F., Mashru, M., Cook, S. and Goy, J.J., 2020. Cardiac ambulatory monitoring: new wireless device validated against conventional Holter monitoring in a case series. *Frontiers in Cardiovascular Medicine*, 7, p.587945.